Find: Frontal Suture



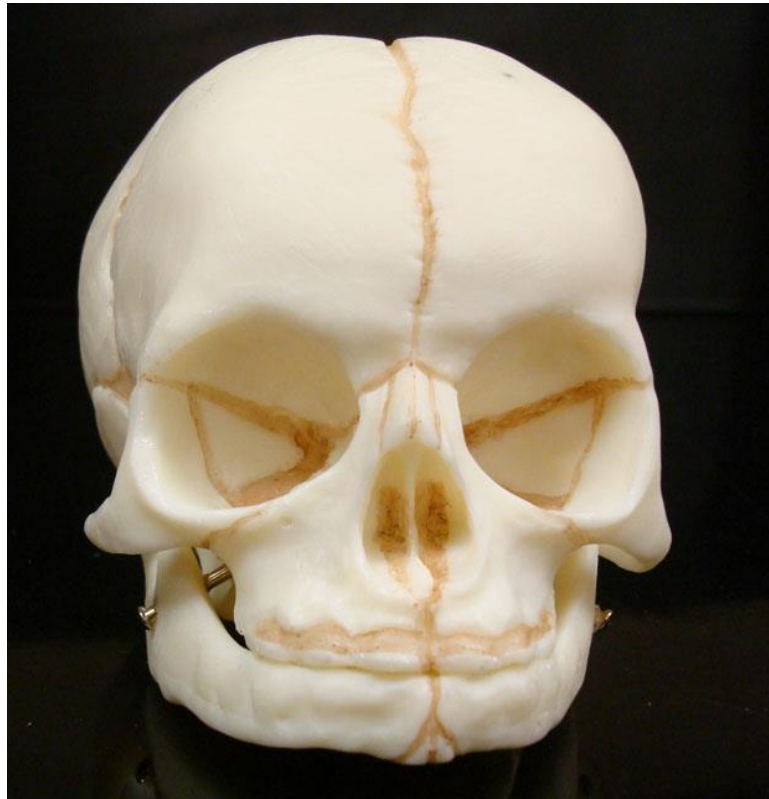

Find: Anterior Fontanel, Posterior Fontanel, Sphenoidal Fontanel,
Mastoid Fontanel



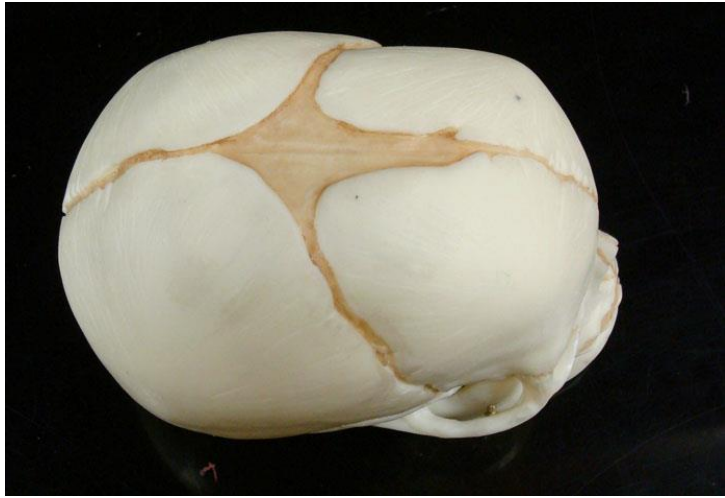

Superior View of Fetal Skull



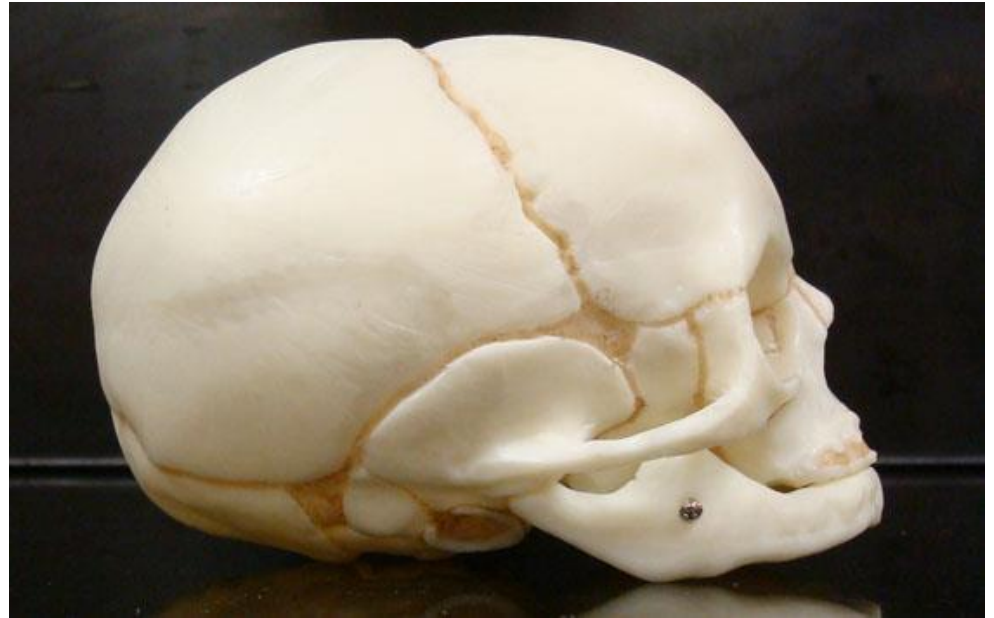

Lateral View of Fetal Skull



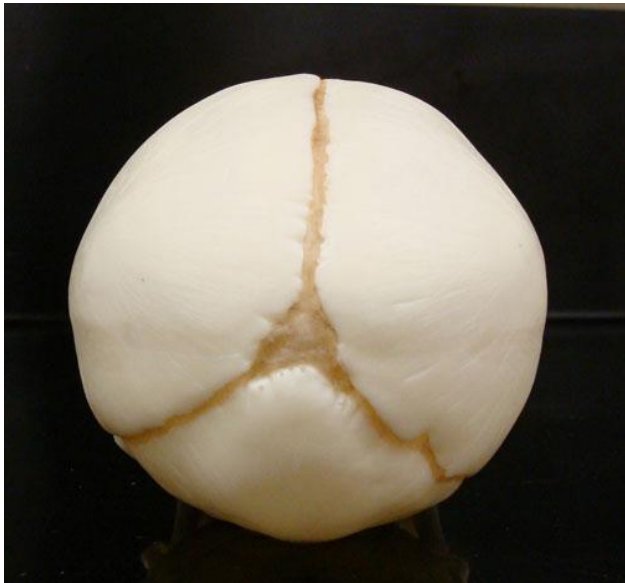

Posterior View of Fetal Skull